

2008

DERMASAVER CASE STUDY

CASE STUDY

NATHAN LITTAUER HOSPITAL NURSING HOME, GLOVERSVILLE, NY



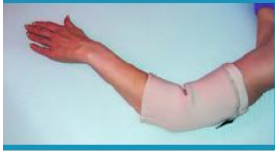

DERMASAVER ELBOW TUBE



■ BY PATRICIA RODECKER, RN, WCC

SKIN CARE TEAM: Yvonne Torres, 7-3 CNA,
Judy Mallory, RN, Patricia Rodecker, RN, WCC

BEFORE USING DERMASAVER ELBOW TUBE



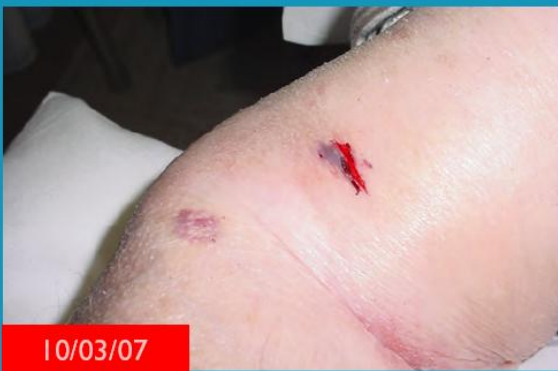

OCT. 03, 2007: 88 year old female with skin tear above right elbow. "V" shaped 1.25cm x 0.25cm scant amount of bleeding. Dressed with Mepitel (Molnlycke), Bacitracin, DSD.

AFTER 9 DAYS USING DERMASAVER ELBOW TUBE



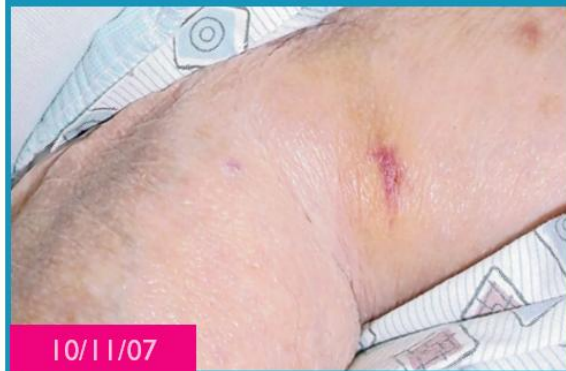

OCT. 11, 2007: Area closed – treatment changed to Remedy Skin Repair Cream BID (Medline). Continued use of DermaSaver Elbow Sleeve.

AFTER 14 DAYS USING DERMASAVER ELBOW TUBE



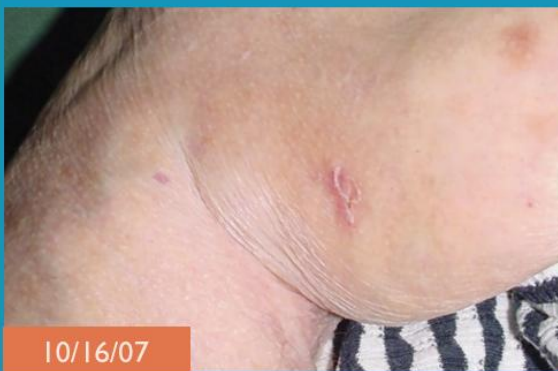

OCT. 16, 2007: Healed, closed wound. Continued use of Remedy Skin Repair Cream and DermaSaver Elbow Sleeve for prevention.

OCT. 24, 2007: DermaSaver Elbow Sleeve – continues to be effective for prevention.

I find now staff are coming to me and requesting DermaSaver products as a preventative measure. They like the ease that they are applied and the comfort to the residents, which has increased compliance.

Sincerely,

Pat Rodecker,
RN, WCC



1-888-771-0977

www.dermasaver.ca