

# 2008

## DERMASAVER CASE STUDY

CASE STUDY

Citronelle Convalescent Center, Citronelle, AL



■ BY SUSAN G. HERRING, ASSISTANT DIRECTOR OF NURSING



DERMASAVER DERMABRIEF

“We had great success with the DermaBriefs in the case study and we are now using them on four other residents to help with their wound healing process and to prevent further wound development.

Below is a week to week record showing progress of the wound.

The resident was admitted on 10-12-2007 with a 1cm x 0.7cm x 0.1cm deep Stage II wound to his sacrum.

After application of the DermaBriefs, the wound decreased in size to 0.2 cm x 0.1cm with no depth and now the wound is healed. We will continue to use the DermaBrief to prevent any further skin breakdown.

Thank you again for developing this wonderful product that is aiding us in our wound care program.”

Susan G. Herring

BEFORE USING DERMASAVER DERMABRIEF



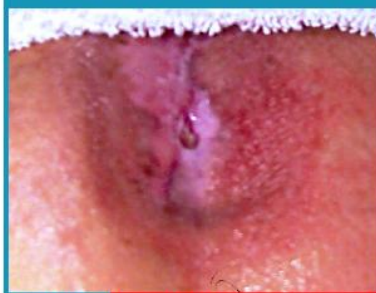

12/10/07 Sacral Wound – STAGE II

1 WEEK USING DERMASAVER DERMABRIEF



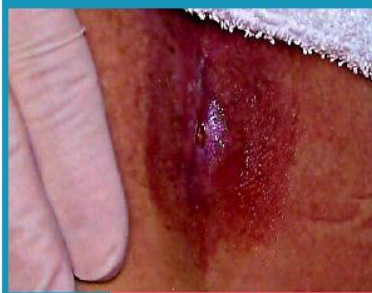

12/17/07 STAGE II

2 WEEKS USING DERMASAVER DERMABRIEF



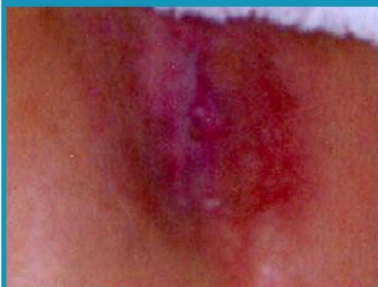

12/24/07 STAGE II HEALING

3 WEEKS USING DERMASAVER DERMABRIEF



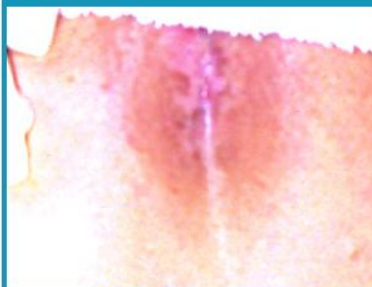

12/31/07 Much Improved

AFTER 4 WEEKS NO OPEN AREAS TO SACRAL WOUND



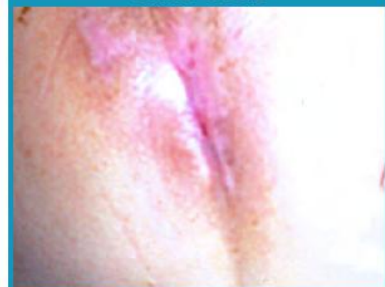

1/4/08 Wound HEALED



1-888-771-0977

[www.dermasaver.ca](http://www.dermasaver.ca)